THE PREVALENCE OF PATOSPERMIA IN MEN AFTER HERNIA REPAIR

Article history: Submitted 18 March 2019 Accepted 5 May 2019

Andrey Protasov, Nina Kulchenko*, Igor Vinogradov, Mariya Navid

Peoples' Friendship University of Russia (RUDN University), Moscow, Russia

*Corresponding Author: kle_kni@mail.ru

ABSTRACT — AIM: to assess the prevalence of patospermia in men after inguinal hernia repair

METHODS. The study was retrospective. We've analyzed the medical documentations of 472 men, who went to andrologist with complaints about the absence of pregnancy of the wife. We've evaluated the presence/absence of inguinal hernia repair in history, duration and nature of infertility, the main parameters of the spermogram (according to WHO criteria, 2010) in all patients.

RESULTS. After inguinal hernia repair the pathospermia in patients persists for more than 3.6+1.2 years. After inguinal hernia repair the obstructive form of male infertility prevails (56,7%). The most severe abnormalities in the semen analysis develops after bilateral hernia repair.

CONCLUSIONS. Inguinal non-tension hernia repair is a risk factor for male infertility in 14.1% of men of reproductive age.

KEYWORDS — Inguinal hernia repair, male infertility, infertility obstructive azoospermia

INTRODUCTION

Hernias of the anterior abdominal wall are the most common human pathology that requires surgical treatment [2, 5, 7]. Every year more than 600 thousand operations on hernia reconstruction are performed in Russia.

According to the latest recommendations of the Guideline modern hernia repair involves the utilization of synthetic grafts to strengthen the posterior walls of the inguinal canal [8]. The effectiveness of mesh implants in the surgical treatment of inguinal hernias has now been proven and is due to a decrease in the frequency of hernia recurrence to an average of 4% [2, 5]. For this reason, today the effectiveness of surgical treatment of inguinal hernias is evaluated not only by medical indicators (relapse, hematoma, seroma, etc.), but also by social criterias – indicators of life quality after surgery [2, 5]. Most recent publications are devoted to the formation of pain syndrome in patients during the postoperative period in the area of operation, of different intensity and duration [1, 8].

Only a few articles indicate a change in reproductive function after inguinal hernia repair [7]. Animal studies have shown that non-tension inguinal hernia repair results in obstruction of vas deferens and impaired spermatogenesis in the testicle [3]. Currently, in Russia there are no reliable statistical indicators of the prevalence of male infertility in patients undergoing hernia repair in the groin region.

Aim:

to evaluate the prevalence of patospermia in men after inguinal hernia repair.

METHODS

The study was retrospective. We've analyzed the medical documents of 472 men who went to the andrologist with complaints about the absence of pregnancy of the wife during the 2017. Inclusion criteria: changes in the spermogram, age 18-50 years, agreement with the processing of personal data. Exclusion criteria: varicocele, hydrocele, testicular tumor, changes in karyotype.

We evaluated the presence/absence of inguinal hernia repair in history, the duration of the postoperative period, the duration and nature of infertility, the main parameters of the spermogram (according to who criteria, 2010): the volume of ejaculate, the concentration of germ cells, the percentage of total mobile (category a+b), active mobile (category a) and normal morphological forms of sperm in all patients.

The statistical analysis was performed using spreadsheets "EXCEL" and "STATISTICA 6.0". The significance of differences between quantitative indicators was assessed using the Mann–Whitney test. Differences were considered significant at p <0.05.

RESULTS

The age of all men was 32.4+8.5 years. According to medical records, 67(14.1%) men had a history of inguinal hernia repair. The duration of infertility in these patients was 3.6+1.2 years. Right-sided inguinal hernia was diagnosed in 35(52,2%) patients, left-sided — in 26(38,8%); double-sided in 6(8,9%). In men who had previously had inguinal hernia repair, obstructive form of infertility was revealed more often — 38(56.7%). Sperm counts are presented in Table 1.

The dependence of sperm parameters on the side of surgery is shown on the Fig. 1. After herniation on

Indicators of ejaculate	Patients after inguinal hernia repair (n=67)	WHO, 2010	P value
Semen volume (ml)	2,1+0,8	>1,5	p>0,05
Sperm concentration (million/ml)	9,3+2,7	>15	p<0,05
Progressive motility (a) %	19+8,5	> 32%	p<0,05
Total motility (a+b) %	23,6+6,2	>40%	p>0,05
Morphology (normal form %)	1,4+0,8	>4%	p<0,05
Leukocytes (million/ml)	0,5+0,3	<1	p>0,05
MAR-test (%)	12+6	<50	p>0,05

Table 1. Indicators of ejaculate in men with inquinal hernia repair in history

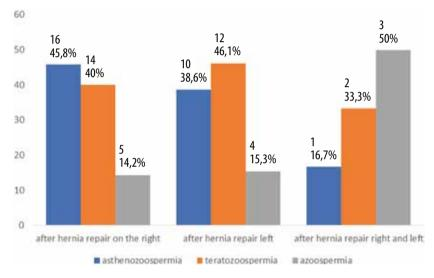

Figure 1. The dependence of sperm parameters on the side of hernia repair is performed (*p<0.05 azoospermia frequency in bilateral hernia repair compared with unilateral).

both sides, the parameters of the ejaculate were significantly worse in patients, in comparison with the performed hernia repair on the right or left sides (p<0.05). There was no significant difference in the criterion of mobility and the number of normal morphological forms of sperm between patients with inguinal hernia repair on the right and left sides (p >0.05).

DISCUSSION

The modern methods of surgical treatment of hernias, including inguinal hernias, involves the operation using a synthetic implant (allogernioplasty), for prosthetics of functionally incompetent anatomical structures of the posterior wall of the inguinal canal [5, 8]. The question of the effect of inguinal hernia repair on spermatogenesis is still under discussion among specialists. The results of a large epidemiological study (n=34 267) for ten years in Sweden show that male infertility develops only in 0.7% of men after unilateral inguinal hernia repair [2]. However, the authors

recognize that patients with bilateral hernia have an increased risk of infertility almost 5 times [2]. At the same time, the results of another randomized study showed that men after non-tension hernia repair had a tendency to reduce the concentration of sperm (p<0.05) [9]. Study by Khodari M. et al. herniation in the inguinal region is shown to cause obstructive azoospermia in 7.8% of cases [4]. According to Maciel L. C. et al. inguinal hernia repair is an operation that presents a potential risk of iatrogenic lesions of the vas deferens, especially in recurrent hernias.

Our study showed that after surgical treatment of inguinal hernia male infertility develops

in every 7 men. We believe that the cause of pathospermia in men after inguinal non-tension hernia repair is edema of the spermatic cord, orchitis, inflammation of local tissues, which leads in most cases to obstruction of the vas deferens. Violation of spermatogenesis in men is global in Russia and around the world. Therefore, men of reproductive age after surgery in the groin need dynamic control of the spermogram and the supervision of not only the surgeon but also the andrologist.

CONCLUSIONS

Inguinal non-tension hernia repair is a risk factor for male infertility in 14.1% of men of reproductive age. After inguinal hernia repair the pathospermia in patients persists for more than 3 years (which means that not only in the early but also in the late postoperative periods). After inguinal hernia repair the obstructive form of male infertility prevails. The most severe abnormalities in the semen analysis develops after bilateral hernia repair.

REFERENCES

- 1. CHARALAMBOUS M.P., CHARALAMBOUS C.P. Incidence of chronic groin pain following open mesh inguinal hernia repair, and effect of elective division of the ilioinguinal nerve: meta-analysis of randomized controlled trials. Hernia. 2018; 22:401–409. doi: 10.1007/s10029-018-1753-9
- 2. HALLEN M., WESTERDAHL J., NORDIN P., GUNNARSSON U., SANDBLOM G. Mesh hernia repair and male infertility: a retrospective register study. Surgery. 2012; 151:94–98. doi: 10.1016/j.surg.2011.06.028.
- 3. Junge K., Binnebösel M., Rosch R., Ottinger A., Stumpf M., Mühlenbruch G. Influence of mesh materials on the integrity of the vas deferens following Lichtenstein hernioplasty: an experimental model. Hernia. 2008; 12:621–626. doi: 10.1007/s10029-008-0400-2
- KHODARI M., OUZZANE A., MARCELLI F., YAKOUBIA R., MITCHELL V., ZERBIB P. Azoospermia and a history of inguinal hernia repair in adult. Prog Urol. 2015; 25(12): 692–697. doi: 10.1016/j. purol.2015.06.008
- 5. KLIMOV A.E., POPOV V.S., BARCHUDAROV A.A., YURIY A.V. Choice of Mesh Implants for Lichten-

- stein Plastic of Male in Reproductive Age. RUDN Journal of Medicine. 2018; 22 (3): 249–257. DOI: 10.22363/2313-0245-2018-22-3-249-257.
- MACIEL L.C., GLINA S., PALMA P.C. Histopathological alterations of the vas deferens in rats exposed to polypropylene mesh. BJU Int. 2007; 100:187–190.
- PROTASOV A.V., KALYAKANOVA I.O., KAITOVA Z.S.
 The Choice of Implant for Hernioplasty of Postoperative Ventral Hernias. RUDN Journal of Medicine.
 2018; 22 (3): 258–264. DOI: 10.22363/2313-0245-2018-22-3-249-257.
- SIMONS M.P., SMIETANSKI M., BONJER H., BITTNER R., MISEREZ M., AUFENACKER T., FITZGIBBONS R., CHOWBEY P., TRAN H., SANI R. International guidelines for groin hernia management. Hernia. 2018; 22(1): 1–165. doi: 10.1007/s10029-017-1668-x
- SUCULLU I., FILIZ A.I., SEN B., OZDEMIR Y., YU-CEL E., SINAN H. The effects of inguinal hernia repair on testicular function in young adults: a prospective randomized study. Hernia. 2010; 14(2): 165–169. doi: 10.1007/s10029-009-0589-8